



CARDIORISK AAA SCREENING

Patient Name: MOON JR, GEORGE Date: 12-08-2023

DOB: 05/26/1940 Sex: M

Referring Provider: NISHANT MAGAR

Vascular Technician: MICHELE WALTERS

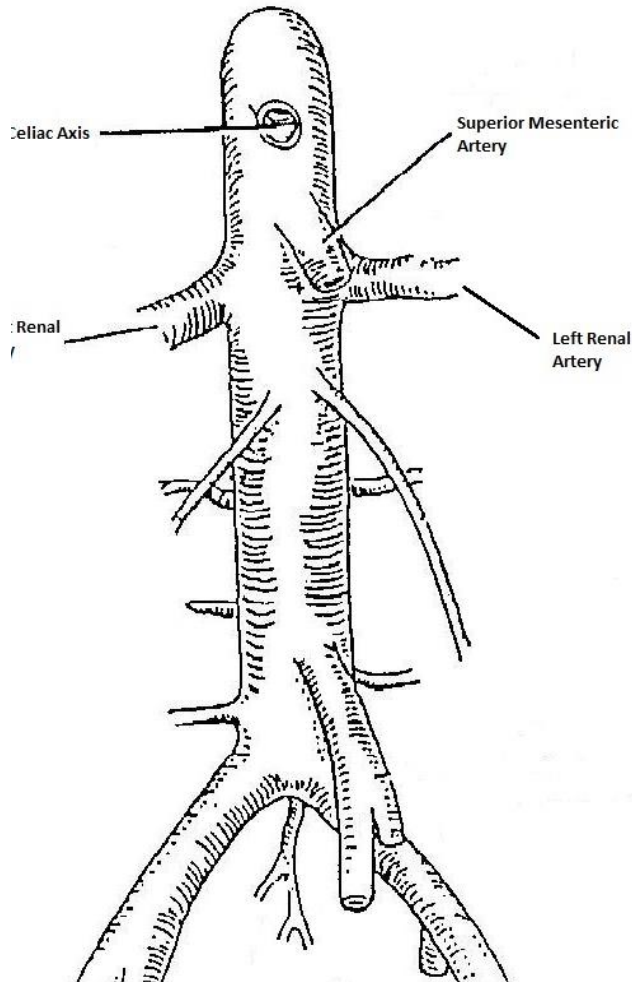

Aorta Prox

2.5 cm Trans X 2.4 cm AP

Aorta Mid

2.0 cm Trans X 2.1 cm AP

Aorta Distal

2.0 cm Trans X 2.0 cm AP

Comments: No Abdominal Aortic Dilatation / Aneurysm was identified in the submitted images. There was no plaque identified in the submitted images.



